

Topical Pre-operative Skin Expansion - Myxoid Liposarcoma Shin

Seventy-nine-year-old female. Pre-op radiation complicates closure.



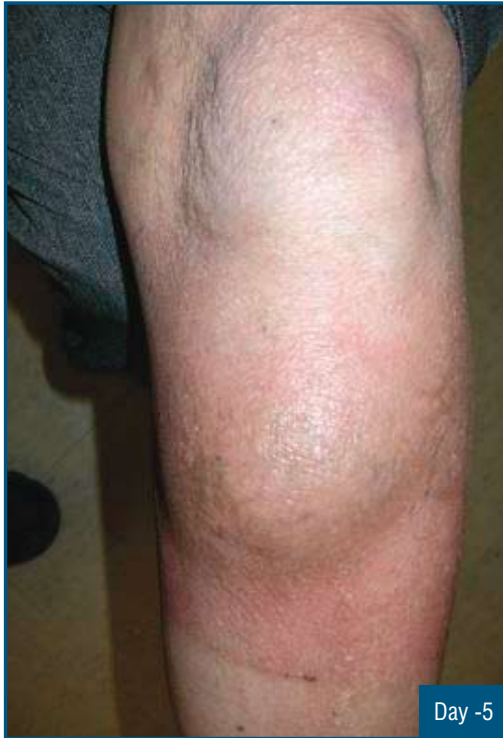

Large tumor below the knee.



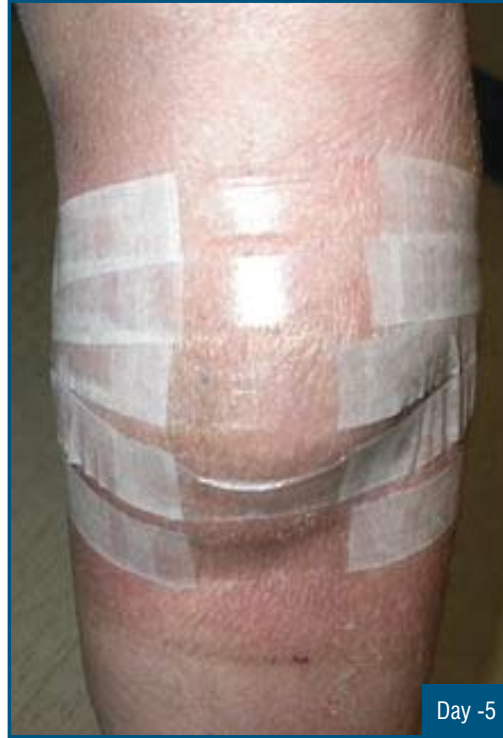

DynaClose applied to the tumor pre-operatively for 5 days.



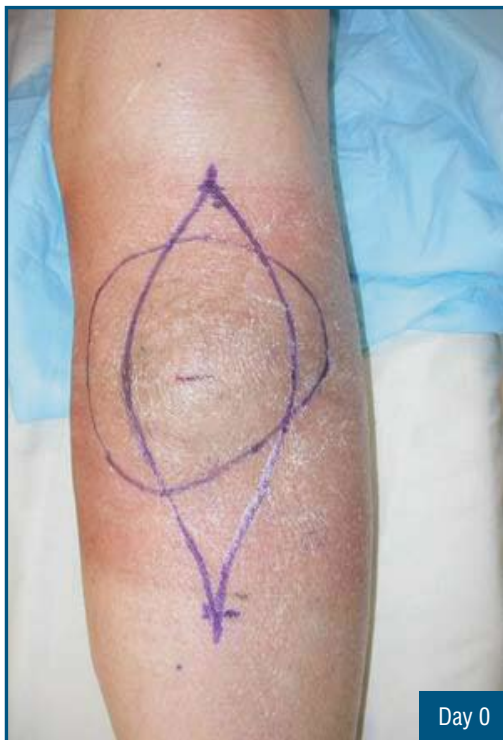

Large area to be excised.



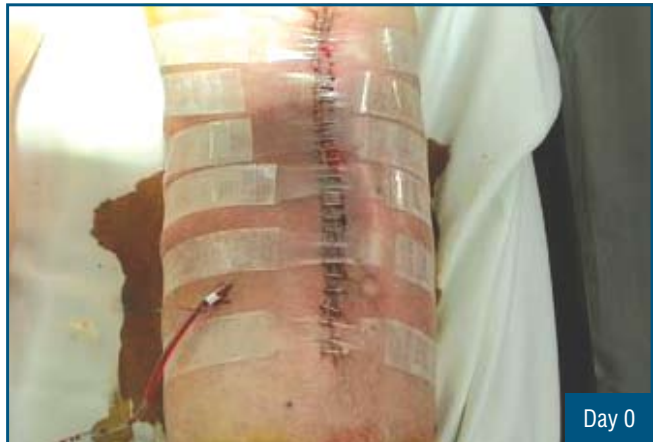

Successfully closed after tumor removal. Resection with negative margins. DynaClose applied for 2 weeks post-op.